

# Torus mandibularis



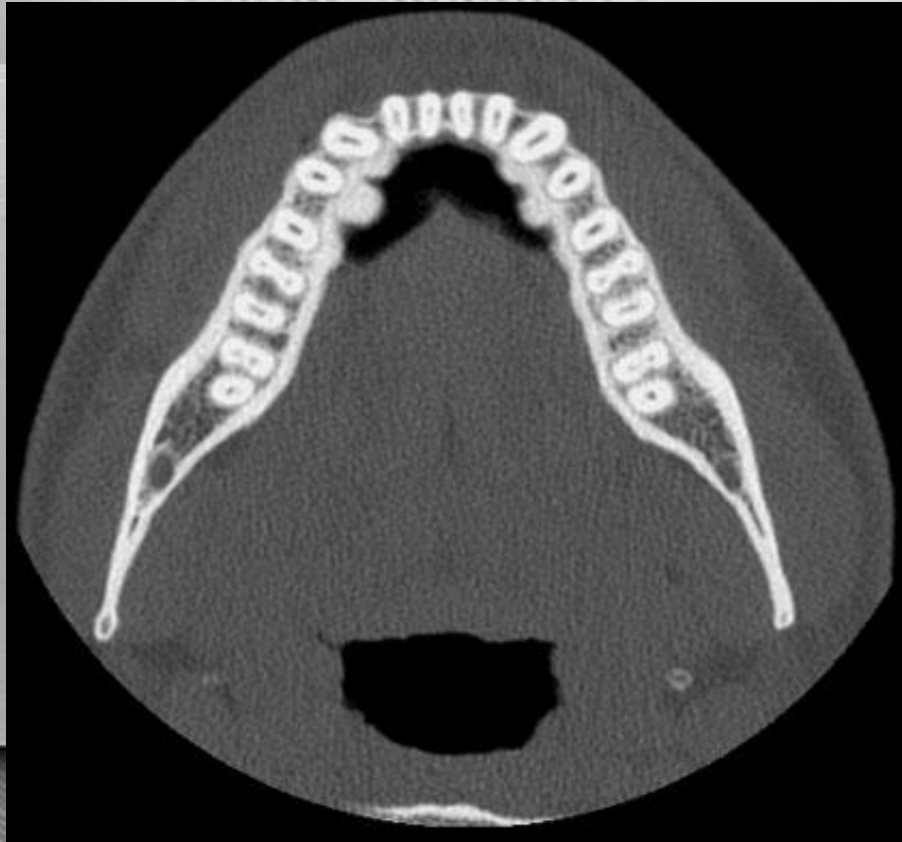

Is a nodular bony protuberance located on the lingual aspect of the mandible.

Mamillar osseous protuberances on the lingual aspect of the mandible