Sjogren Syndrome (Honey comb appearance)



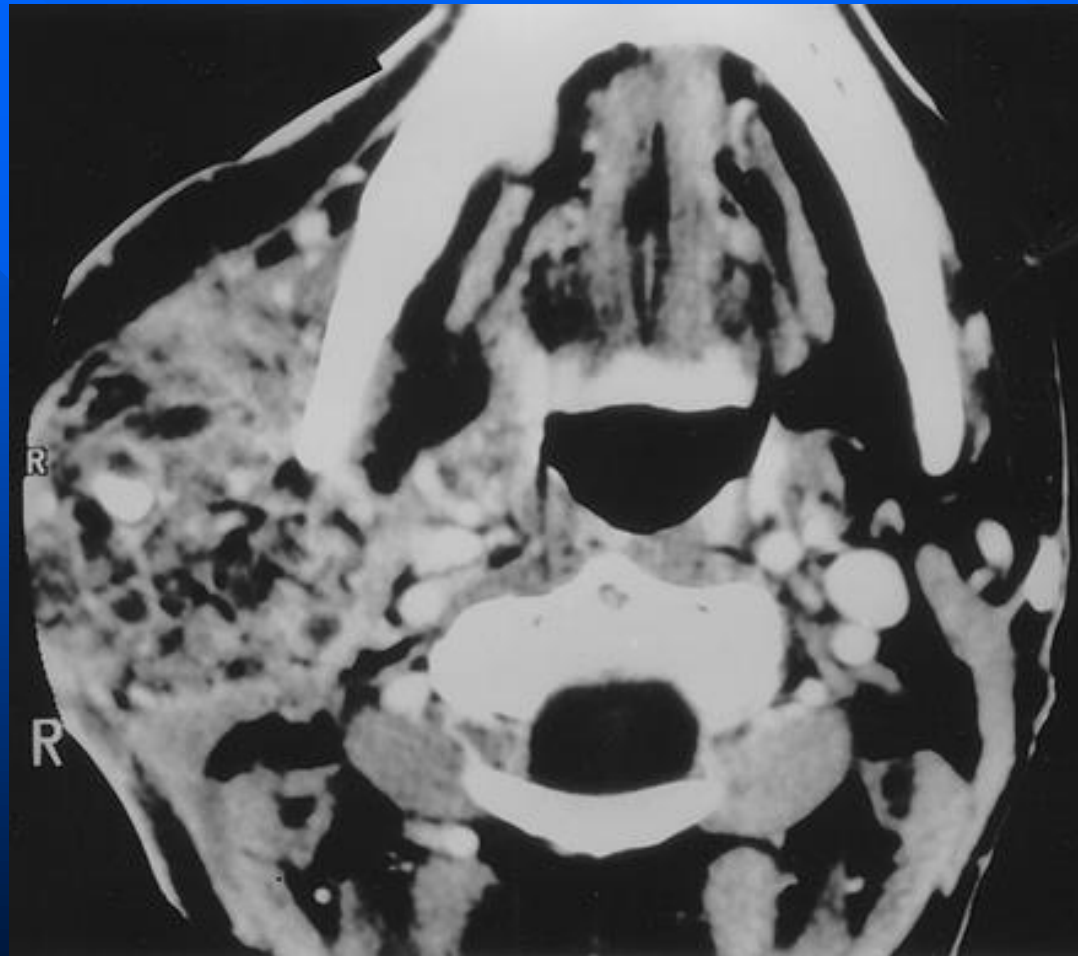

Sjogren Syndrome

DDX: Bilateral Cysts
Sjogren Syndrome
lymphoepithelial cysts
Warthin's



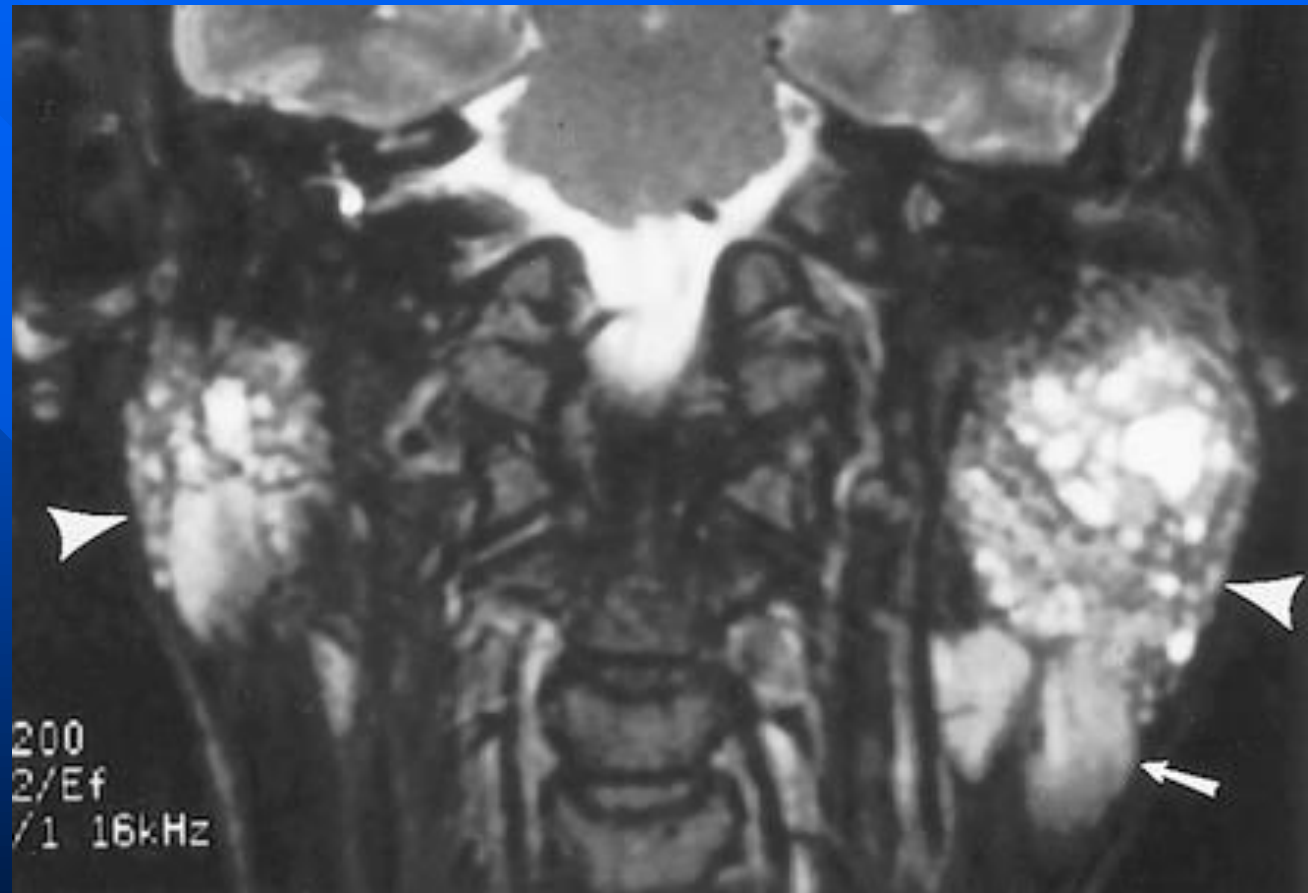

Sjogren Syndrome

“salt and pepper appearance”



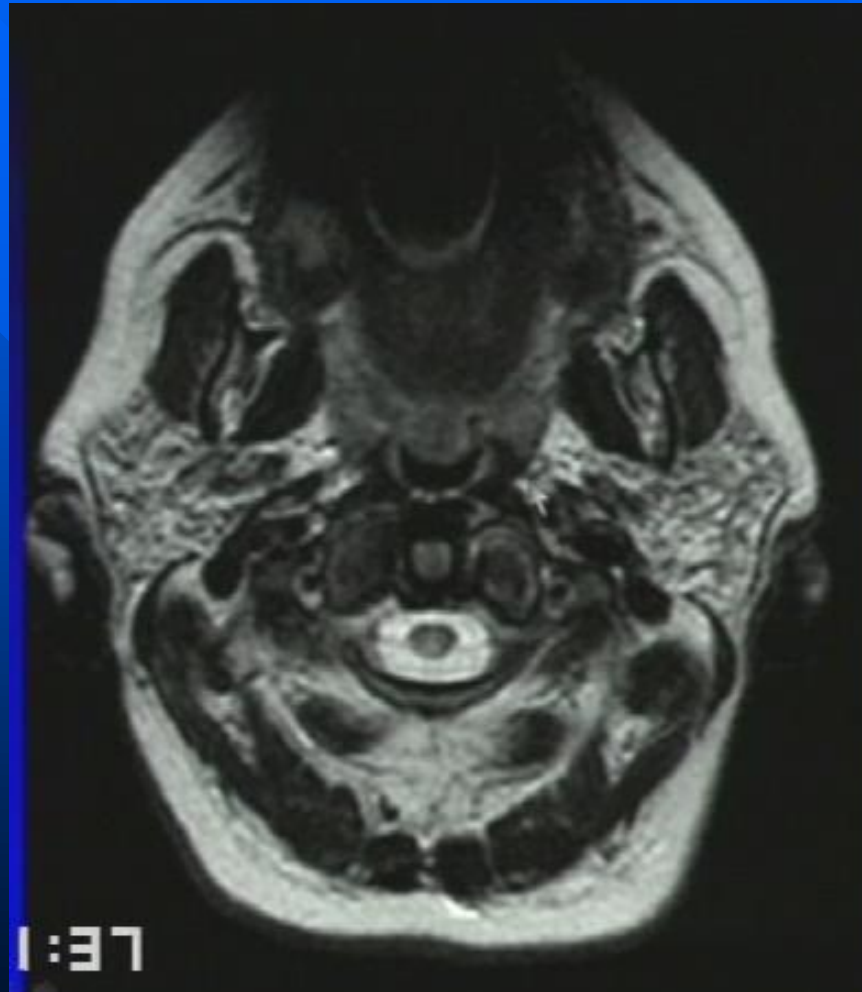

Sjogren Syndrome

Extraparotid manifestations

Usually B/L, If U/L suspect Infection or Tumor

44X increased risk NHL upto 20 yrs after dx-salivary or extra salivary

Usually B Cell origin -express IgM K