

# Vertebral artery

- Enters at C6
- V3 (Sub-occipital) common for dissection
- If it extends to V4 ( Intra-dural), it can cause SAH
- Left is usually dominant

# Vertebral artery

Posterior cerebral arteries

Basilar artery

V4 (Intradural)

V3 (C2 to dura)

V2 (foraminal)

V1 (pre-foraminal)



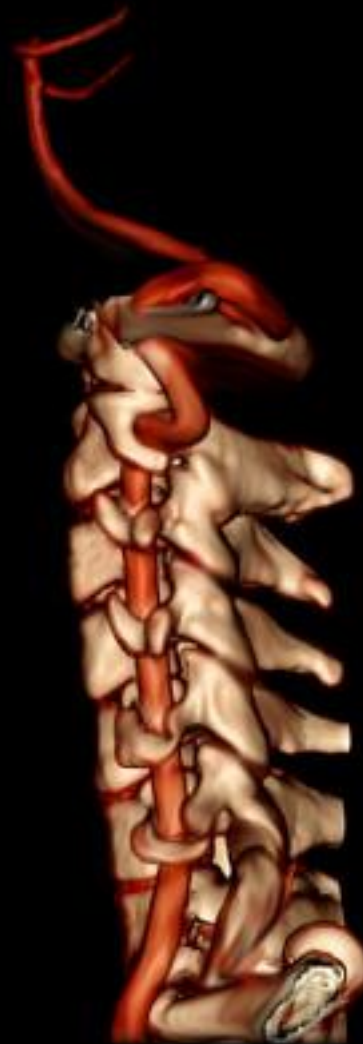

*F Gaillard*  
2008  
© Radiopaedia.org

# Vertebral Artery

1. Preforaminal

2. Foraminal

3. Suboccipital

4. Intradural

