Bilateral persistent hypoglossal arteries (PHA)



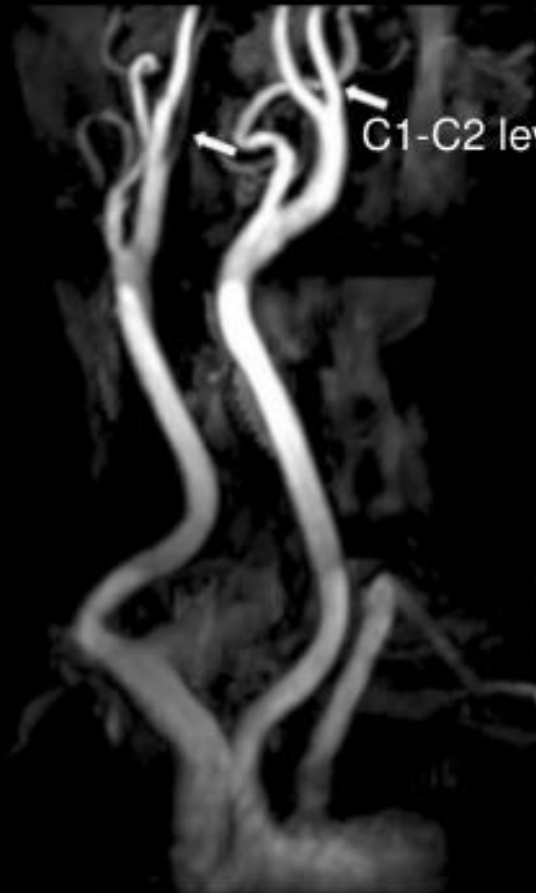

C1-C2 level



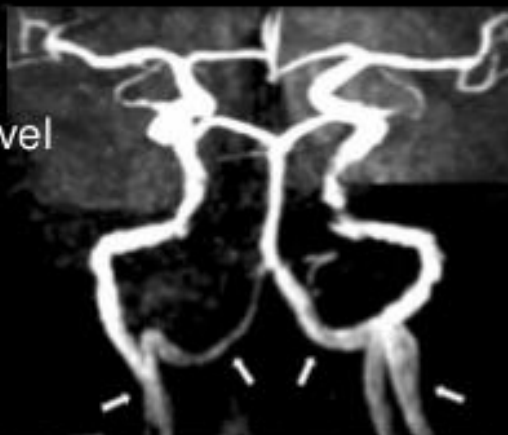

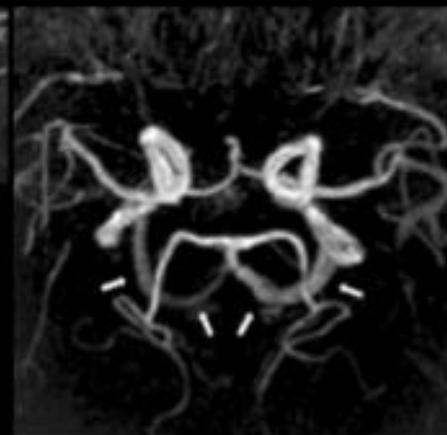

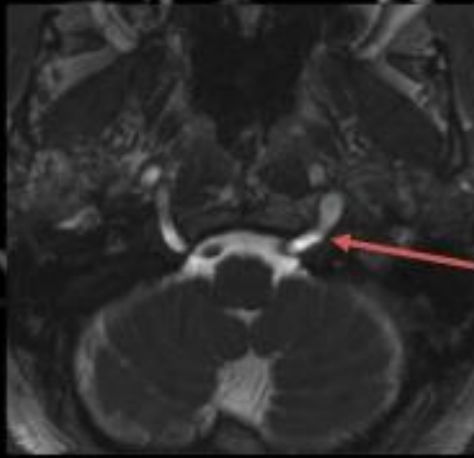

Thru Hypoglossal canals

Double carotid bifurcation: persistent hypoglossal artery

